International Journal of Medical Science in Clinical Research and Review

Online ISSN: 2581-8945

Available Online at http://www.ijmscrr.in Volume 3|Issue 04 (July-August) |2020 Page: 134-136

Case Report

External ophthalmomyiasis in urban area: report of three cases

Authors:

Hatim Boui, Yassine Mouzari, Fouad al Asri, Karim Reda, Abdelbarre Oubaaz

Department of Ophthalmology, Military Training Hospital Med-V, Rabat, Morocco, Department of Ophthalmology, Military Training Hospital Med-V, Rabat, Morocco; Department of Ophthalmology, Military Training Hospital Med-V, Rabat, Morocco. ophtalmology Professor, Department of Ophthalmology, Military Training Hospital Med-V, Rabat, Morocco; ophtalmology Professor, Department of Ophthalmology, Military Training Hospital Med-V, Rabat, Morocco;

Corresponding Author:

Hatim Boui

Article Received 15-06-2020, Accepted 05-07-2020, Published 16-07-2020

ABSTACT:

Ophthalmomyiasis is an ocular myasis du to man's parasitism by fly larvae, most frequently by Oestrus ovis which generally parasitizes sheep and goats nasal cavities. The infestation usually occurs by direct contact The ocular involvement occurs in less than 5% of all human myasis cases [2]. Ophthalmomyiasis is classified as external when larvae are presents on the conjunctiva and it's categorized as internal when there is an intraocular penetration of the larvae. Some cases of external ophthalmomyiasis had been reported in various parts of the world mainly in rural areas and still remain rare in urban areas. The external ophthalmomyiasis prognosis is generally good after appropriate treatment, except in case of transformation to internal ophthalmomyiasis which is a serious eye condition that might be sight-threatening. The particularity of the three cases that we reported is that they all occurred to military men in urban area. The slit lamp examination in those three cases showed translucent, mobile and photophobic larvae found within the cornea and conjunctival cul-de-sac. Then we have proceeded to a mechanic extraction of the larvae and gave a topical antibiotic to prevent a super infection. We have observed a regression of physical signs and symptoms after 24hours.

Keywords: ophthalmomyiasis, ocular myasis, parasitism

INTRODUCTION:

Ophthalmomyiasis is an ocular myasis due to an infestation of the eye by fly larvae, most commonly caused by Oestrus ovis that usually parasitizes sheep nasal cavities [1]. The infestation generally occurs by direct contact. The ocular involvement occurs in less 5% of all human myasis cases [2]. than Ophthalmomyiasis is classified as external when larvae are on the conjunctiva and as internal when there is an intraocular penetration of larvae [3]. Some cases of external ophtalmomyiasis were reported in different countries mainly in rural areas. It still remains rare in urban areas. The external ophthalmomyiasis prognosis is generally good after appropriate treatment, except in case of transformation to internal ophthalmomyiasis which is a serious eye condition that might be sight threatening [5, 6]. The particularity of the cases that we reported is that they all occurred to military men in urban area.

Observations:

We herein report three cases of patients admitted in the eye emergency department of Moulay Ismail Military Hospital of Meknes:

First case:

A 42-year-old patient who had no medical history and did no use any topical or systemic medication was admitted in the emergency room for a red and painful right eye with itchiness, watering eye and ocular foreign body sensation. He have had a little ocular traumatism caused by a fly three days before the onset of symptoms. The examination of the right eye showed a conjunctival hyperaemia and a slight chemosis with a conserved visual acuity. The slit lamp examination revealed five translucent and photophobic larvae within the cornea and conjunctival cul-de-sac. Fluorescein test was negative. [Figure 1]

The rest of the ophthalmological examination showed no other abnormality and eliminated an internal damage. Examination of the Adelphe eye was without any particularity.

Second case:

A 31 year old patient who had no medical history was admitted in the emergency room for a red and painful right eye with similar symptoms than the precedent case. He have had a little ocular traumatism caused by a fly 24 hours before his admission. The slit lamp examination of the right eye revealed three translucent, mobile and photophobic larvae also found within the cornea and conjunctival cul-de-sac and the Fluorescein test was negative too. [Figure 2] The rest of the ophthalmological examination showed no other abnormality and eliminated an internal damage and the examination of the Adelphe eye was normal.

Third case:

A 37-year-old patient who had no medical history was admitted in the emergency room for a red and painful left eye with comparable symptoms than the precedent cases, further to an ocular contact with a fly three day before. The slit lamp examination of the left eye also showed three translucent, mobile and photophobic larvae found within the cornea and conjunctival culdesac and the Fluorescein test was also negative. The rest of the ophthalmological examination and examination of the Adelphe eye were normal too. In these three cases, we have proceeded to a mechanic extraction of the larvae under local anesthesia associated with eye and lachrymal duct wash with normal saline solution, followed by a topical antibiotic (with macrolid), corticosteroids and rewetting drops. The larvae were sent to parasitological laboratory for identification. [Figure 3] The specimens were identified as Oestrus ovis larvae. We have observed a regression of physical signs and symptoms after 24hours

DISCUSSION:

External human ophthalmomyiasis is a cosmopolitan infection but seems more frequent in mediterranean countries and in the Middle East. It usually occurs in rural areas where the populations are living in contact with ungulates, sheep and goats [4] in contrast with our patients who are military personnel living far from breeding areas. Oestrus ovis usually called sheep nasal botfly is a fly which larvae development requires an intermediate hosts (cheeps and goats))[7]. The man's infestation occurs accidentally by a larval deposition by a female fly in the eye during the seasons from the spring to the autumn [4].

Our three patients were admitted to hospital during the months of October and November (autumn). All the clinical signs of the ophthalmomyiasis are summed up by the signs of an acute conjunctivitis The interrogation found a history of direct eye contact with a fly. It was the case of our three patients. Diagnosis is usually easy with the slit lamp. The treatment is based on a mechanical removal of the larvae associated with local antibioprophylaxis to prevent a super infection. In case of no management of the infestation, there is a risk of internal ophthalmomyiasis with a possibility of panuveitis and retinal detachment occurrence [5]. Hence, external ophthalmomyiasis caused by Oestrus ovis is an etiology of acute conjunctivitis that should not to be ignored in all regions of the world for the purpose of treating it in early stage of external ophthalmomyiasis.

CONCLUSION:

The external ophthalmomyiasis is a common condition among shepherds. Its frequency outside pastoral areas is relatively rare. The treatment consists of the removal of the larvae associated with a saline solution and local antibioprophylaxis. The prevention is important especially in developing countries, based on the education of the at-risk population for a quick and early treatment of this zoonosis.

Figures :

Figure 1(a,b) : Macroscopic appearance of Oestrus ovis larvae in the right eye of the first patient (a,b)

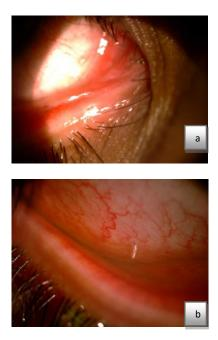

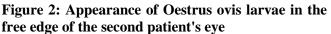

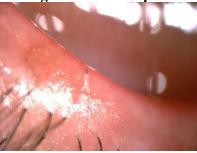

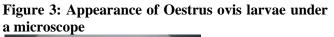

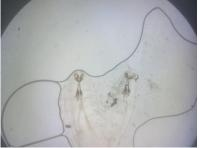

<u>I certify That</u>: The authors have obtained all appropriate patient

consent forms.

The article has not been presented in a meeting. The authors did not receive any financial support from any public or provate sources.

The authors have no finanacial or proprietary interest in a product, method, or material described here.

Conflict of Interest:

I certify that:

-There is no conflict of interest in the work we submit

<u>REFERENCES</u>:

1. Ducourneau D. Ocular myiasis. Med Trop, 1981; 41: 511-4.

2. MC Ziemianski, Lee KY, FN Sabates. Internal ophthalmomyiasis. Arch Ophthalmol. 1980; 98: 1588-1589.

3. Gupta VP, Baveja UK. Ophthalmomyiasis externa caused by the nasal botola of the sheep Oestrus ovis. Indian J Ophthalmol. 1988; 36: 41-42.

4. Dorchies Ph. Comparative pathophysiology of myiasis with Oestrus ovis (Linnaeus 1761) in humans and animals. Bull Acad Nat Méd, 1977; 181: 673-84. 5. R. Khoumiri, L. Gaboune, A.Sayouti, A.Moutaouakil. Internal ophthalmomyiasis: about two cases. J Fr Ophtalmol., 2008; 31, 3, 299-302

6. Ouattassi N El, Laaribi N, Alsubari A, Asri F El, Reda K, Oubaaz A. Ophthalmomyase Externe En Milieu Urbain 2018; 13: 4–5. https://doi.org/10.9790/3008-1302060102.

7. Rodhain F, Perez C. the myiasogenic dipterans In: Handbook of medical and veterinary entomology. Paris: Maloine ed; 1985. P. 249-65